



Case Report

# **APOS Trends in Orthodontics**



# Non-surgical treatment of a severe deep bite with aligners and miniscrew: A hybrid approach

Niki Arveda<sup>1</sup>, Anna Colonna<sup>1</sup>, Giuseppe Siciliani<sup>1</sup>, Luca Lombardo<sup>1</sup>

<sup>1</sup>Department of Orthodontics, Postgraduate School of Orthodontics, University of Ferrara, Ferrara, Italy.



\***Corresponding author:** Anna Colonna, Postgraduate School of Orthodontics, University of Ferrara, Ferrara, Italy.

dr.annacolonna@gmail.com

Received: 24 August 2023 Accepted: 17 January 2024 EPub Ahead of Print: 08 April 2024 Published: 13 May 2024

**DOI** 10.25259/APOS\_187\_2023

**Quick Response Code:** 





# ABSTRACT

This case report describes an orthodontic treatment combining aesthetic aligners with miniscrews and auxiliaries in an adult patient with Class II skeletal pattern and severe deep bite. A 38-year-old hypodivergent male patient with skeletal class II and severe deep bite presented for orthodontic treatment. The patient refused orthognathic surgery and conventional fixed multibracket treatment in favor of aligners in association with the use of miniscrews. The entire treatment was completed within nine months. Smile line and facial profile were improved, and post-treatment panoramic radiography showed good root parallelism, no sign of crestal bone height reduction, and no evidence of apical root resorption. The patient was satisfied with the aesthetic and functional outcomes. This case report illustrates that aligners associated with miniscrews and auxiliaries may be used to treat severe deep bite in certain cases.

Keywords: Aligners, Miniscrew, Deep bite, Adult treatment

# INTRODUCTION

Nowadays, aligners are among the main orthodontic options in both adolescents and adults, as the demand for esthetic orthodontic treatment is growing in both groups of patients.<sup>[1-4]</sup> Thanks to their esthetic properties and reduced emergency occurrence.<sup>[5,6]</sup> New aligner materials are in constant research and development,<sup>[7]</sup> and it is becoming possible to treat ever more complex malocclusions.<sup>[6,8]</sup> However, aligners still have significant biomechanical limitations that sometimes either preclude their use or oblige the patient to accept very long treatment times.<sup>[9,10]</sup> Among the least predictable movements are the rotation of conical teeth,<sup>[11,12]</sup> movements requiring root control,<sup>[13,14]</sup> and movements on the vertical plane.<sup>[15-17]</sup> In contrast, the literature agrees that aligners are particularly efficient and efficacious when performing tipping movements.<sup>[11,16]</sup>

To reconcile the esthetic demands of the patients with the predictability of results, it is now possible to offer hybrid treatments. These combine aligners with auxiliaries (e.g., simple buttons, sectional archwires and/or elastics) or more complex devices depending on the clinical requirements.<sup>[18,19]</sup>

Due to the biomechanical limitations of aligners,<sup>[9,10]</sup> one of the most complex cases to resolve using aligners alone is deep bite.<sup>[15-17]</sup> The literature reports several strategies for aligner-based correction of deep bite. These include the use of anterior bite ramp and vertical elastics to extrude the posterior sectors and overcorrection of the planned movements in the digital setup (i.e.,

This is an open-access article distributed under the terms of the Creative Commons Attribution-Non Commercial-Share Alike 4.0 License, which allows others to remix, transform, and build upon the work non-commercially, as long as the author is credited and the new creations are licensed under the identical terms. ©2024 Published by Scientific Scholar on behalf of APOS Trends in Orthodontics

intrusion of the frontal sector) in order to level the Spee curve. Furthermore, horizontal rectangular attachments on the premolars and first molars can be used to increase retention and transmit the necessary force to the teeth.<sup>[20,21]</sup>

However, as deep-bite correction involves proclination, leveling the Spee curve becomes even more complex when there is little crowding in the lower arch. In such cases, vestibularization of the frontal sector, which would facilitate bite opening,<sup>[15]</sup> must necessarily be limited in order to avoid opening spaces.

# **CASE REPORT**

The following case report illustrates how innovative hybrid treatments that exploit the potential of both aligners and their setups and the advantages of skeletal anchorage enable the treatment of cases of severe deep bite with predictable outcomes and much reduced treatment times.

# Diagnosis

A 38-year-old male patient presented with a complaint of discomfort in the upper retroincisal area due to anomalous contact between the margins of the lower incisors and the palatal mucosa. In addition, he was unhappy with his smile esthetics and requested an esthetic treatment that would resolve his functional issues and improve the look of his smile.

Extraoral examination showed excessive upper incisor exposure and wide buccal corridors. The upper midline appeared correctly centered in the face, but the profile had the convex appearance characteristic of Class II malocclusion [Figure 1].

Intraoral examination revealed edge-to-edge dental Class II on both sides, slight crowding in both arches, severe deep bite, and a slight deviation (1 mm) of the lower midline towards the right with respect to the upper midline. The Spee curve was very deep due to overeruption of the lower front section, but the overjet was normal due to significant retroclination of the upper incisors opposing the normally inclined lower incisors [Figures 2 and 3].

Cephalometric analysis [Figures 4 and 5] confirmed these clinical findings and showed a Class II relationship (A point, nasion, B point (ANB) 7.3°, distance between the projections of A point and B point on the occlusal plane (WITS) appraisal 11) due to a retrognathic mandible (sella, nasion, B point [SNB] 75.7°) in a short face (Frankfort mandibular plane angle [FMA] 20.1°). The maxillary central incisor to sella nasion (SN) angle was 87°, and the angle between mandibular plane and long axis of the lower incisor (IMPA) was 82°, as reported in [Table 1]. Overjet was normal, but overbite was wide.

Panoramic radiography revealed full dentition, a lack of bone defects, no infection, and no temporomandibular joint abnormalities. The periodontal biotype and oral hygiene were good [Figure 6].



Figure 1: Pre-treatment extraoral photographs.

Table 1: Pre- and post-treatment cephalometric values.

	Pre-	Post		Standard
	treatment	treatment	Ref. Value	deviation
	value	value		
SNA (°)	83.0	83.0	82.0	3.5
SNB (°)	75.7	76.2	80.0	3.0
ANB (°)	7.3	6.8	2.0	2.0
Wits apparisal (mm)	11	6.5	0.0	1.0
FMA (°)	20.1	23.5	26.0	5.0
MP-SN (°)	31.1	30.9	33.0	6.0
Palatal-Mand-Angle (°)	25.2	25.3	28.0	6.0
PP-OP (°)	3.9	8.8	10.0	4.0
Mand plane to Occ Plane (°)	21.3	16.5	18.0	5.0
U1-APo (mm)	2.1	3.1	6.0	2.2
L1-APo (mm)	- 3	0.5	2.0	2.3
U1-Palatal plane (°)	82.0	87.8	110.0	5.0
IMPA (°)	89.0	99.0	95.0	7.0
OVERJET	1.0	1.0	3.5	2.5
OVERBITE	8.2	2.3	2.5	2.0

SNA: Sella nasion point A, SNB: Sella nasion point B, ANB: A point, nasion, B point, FMA: Frankfort mandibular plane angle, MP-SN: Mandibular plane-sella nasion, PP-OP: Palatal plane-OP: Occlusal plane, Occ: Occlusal, U1-APo: Linear distance between tip of upper incisor and A point to Pogonion line, L1-APo: Distance between tip of lower incisor and A point to Pogonion line, U1: Palatal plane: Angle between long axis of upper incisor inclination and palatal plane, IMPA: Angle between mandibular plane and long axis of the lower incisor.

## Treatment objectives

The primary objectives were deep-bite correction and molar and canine Class I. Additional goals were to correct the crowding and obtain ideal overjet and overbite, centering the lower midline with the upper midline, improving facial esthetics, and reducing black buccal corridors during smile.

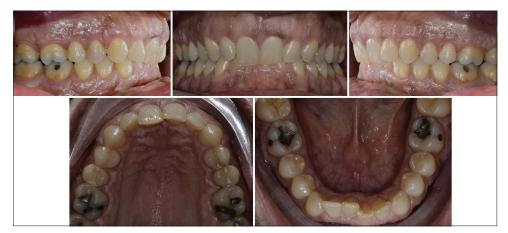

Figure 2: Pre-treatment intraoral photographs.

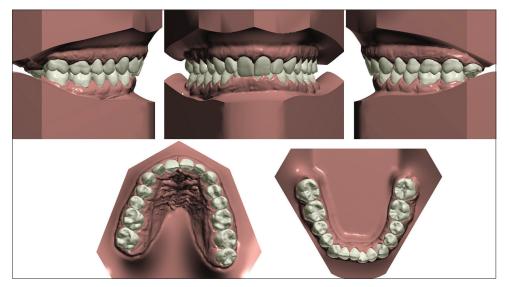

Figure 3: Initial study models.

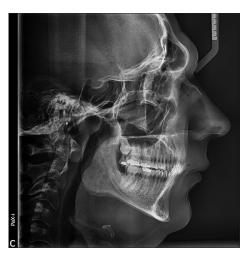

Figure 4: Pre-treatment lateral X-ray.

#### **Treatment alternatives**

Due to the profile esthetics and severity of the cephalometric values, which revealed skeletal Class II with a WITS appraisal value of 11, the first treatment option proposed to the patient was a combined surgical and orthodontic approach. Specifically, two lower premolars would be extracted in association with bilateral sagittal split osteotomy and genioplasty. This option would have led to a significant improvement in not only the profile but also smile esthetics. However, the patient refused this option, as his main concern was resolving the discomfort in the upper incisal area, and, as far as possible, improving his smile esthetics by means of an esthetic and removable appliance.

Nevertheless, fixed multibracket treatment with extraction was considered, but was ultimately rejected due to potential

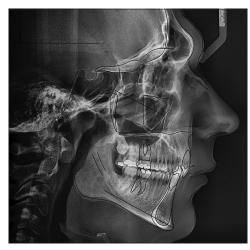

**Figure 5:** Pre-treatment radiographs and cephalometric tracing, pre-treatment cephalometric tracing (black line).

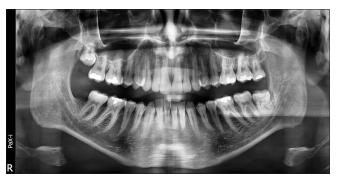

Figure 6: Pre-treatment panoramic radiograph.

worsening of the profile, and the patient's insistence on aligner therapy. Other treatment options involving extraction, for example, fixed mandibular advancement, were also excluded. According to the literature,<sup>[9]</sup> aligners would not efficaciously control the necessary anterior torque. Furthermore, in an adult patient, fixed mandibular advancement would have led to exclusively dentoalveolar movement.

Hence, we elected for a non-extraction treatment, using aligners aided by miniscrews to level the Spee curve by intruding the lower frontal group with the maximum possible vertical control of the posterior sectors. Indeed, extrusion of the posterior sectors would have increased the divergence and consequently posteriorly rotated the mandible, ultimately worsening the profile and skeletal Class II.

## **Treatment progress**

The pre-treatment setup involved a series of 16 aligners per arch (F22 Sweden and Martina, Due Carrare, Italy) to align the upper teeth by vestibular movement of the incisal sector and roughly 2.5 mm of intrusion of the frontal sector from

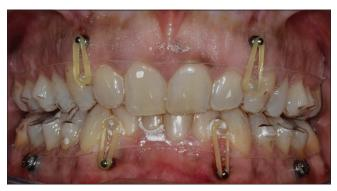

**Figure 7:** Treatment progress: using elastics to intrude the anterior sector.

canine to canine. To aid this intrusion movement, wide beveled attachments were positioned on the second premolars and first molars and horizontal rectangular attachments on the first premolars.<sup>[15]</sup> Furthermore, two miniscrews (Spider Screw Pin  $1.3 \times 8$  mm) were inserted between the 12 and 13, and between the 22 and 23, to be used in conjunction with elastics [Figure 7]. As regards the lower arch, the setup involved 5.5 mm of intrusion and slight vestibularization of the frontal sector. As in the upper arch, wide beveled attachments were applied to the posterior sector to stabilize the aligner and counterbalance the vertical force in the anterior sector.<sup>[15]</sup> In the posterior sectors, a slight intrusion movement (1 mm) was planned to prevent any extrusion as a consequence of exerting anterior intrusive forces. Four miniscrews were inserted in the lower arch at the first sitting: two in the anterior region, between teeth 32 and 33 and between the 42 and 43 (Spider Screw Pin  $1.3 \times 8$  mm); and two in the posterior sector, between the 35 and 36 and between the 45 and 46 (Spider Screw K1  $1.5 \times 8$  mm). The posterior miniscrews were positioned bearing in mind that two more would be inserted in the premolar area once the anterior miniscrews had been lost due to the sizable degree of intrusion planned. Furthermore, if necessary, the posterior miniscrews could be used in combination with an elastic stretched between the miniscrews and the posterior sectors of the archwire to prevent their extrusion [Figure 8]. For biomechanical reasons, an intrusion force was applied directly to the aligners rather than the teeth to be intruded. This was made possible, thanks to the use of purpose-designed pliers (SmartPliers®), which are able to thermoform buttons in the required areas of the aligners.

After three months, the upper miniscrews were removed, and the lower anterior miniscrews were replaced with two miniscrews inserted between the 35 and 34 and the 43 and 44. Two sectional appliances were then created using  $18 \times 25$  SS archwires passing through the slots of the homolateral miniscrews. This provided a point of application for the elastic in the anterior sector, and at the same time stabilized the system against the intermittent forces it exerted, without hindering the intrusion of the incisors and canines [Figures 9-11].

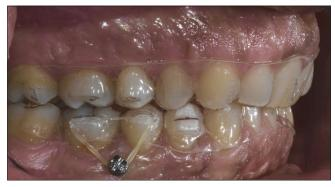

Figure 8: Treatment progress: use of elastics in the posterior sector.



**Figure 9:** Treatment progress: removal of anterior miniscrews and creation of sectionals for attachment of the elastics necessary to intrude the lower anterior sector.

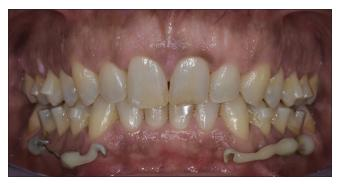

**Figure 10:** Treatment progress: removal of anterior miniscrews and creation of sectionals for attachment of the elastics necessary to intrude the lower anterior sector.

After the first series of 16 aligners, the refinement phase commenced. This involved a series of four aligners and continuing the intrusive traction in the lower arch alone supported by miniscrews and elastics [Figure 11]. In addition, 6-oz elastics were applied directly to the aligners at the lower first molar and upper canine to perfect the Class I. After 20 pairs of aligners and months of active therapy, splinting was performed in both arches and post-treatment records taken. [Figures 12-14]. In order to improve esthetics and function, we also planned reconstruction of the margins of teeth 3.1 and 3.2.

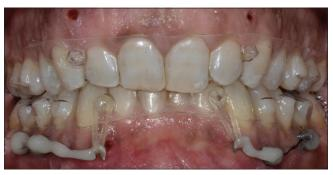

Figure 11: Treatment progress: intrusion of the lower anterior sector.

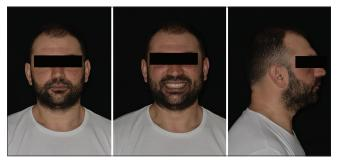

Figure 12: Post-treatment extraoral photographs.

#### **Treatment outcomes**

The treatment was completed in nine months. The crowding had been corrected, the dental midlines centered, and the molar and canine class approached Class I on both sides; the overjet remained correct, there was good light contact in the anterior sector, and the overbite had been considerably reduced [Figures 13 and 14]. Cephalometric analysis [Table 1, Figures 15 and 16] showed that the treatment had been completed without altering the divergence, which remained largely stable. As regards the inclination of the lower incisors, the IMPA had been increased by 10° (from 89° to 99°), as a consequence of the mechanics of correcting the dental class and leveling the arches. The upper incisors had been proclined by roughly 6° (from 82° to 88°).

The extraoral photos [Figure 12] showed great improvement in the patient's profile and increased lower lip prominence. Analysis of the panoramic radiograph [Figure 17] showed that the treatment had been completed with acceptable root parallelism and no signs of root resorption, despite the significant degree of intrusion achieved in the frontal sector. Superimposition of pre- and post-treatment cephalometric tracings [Figure 18], carried out according to the methodology described in the image captions (as developed by Professor Björk),<sup>[22,23]</sup> revealed that slight distalization of the upper molars had been achieved; this, in conjunction with the slight mesialization of the lower

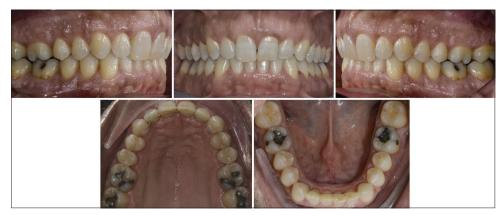

Figure 13: Post-treatment intraoral photographs.

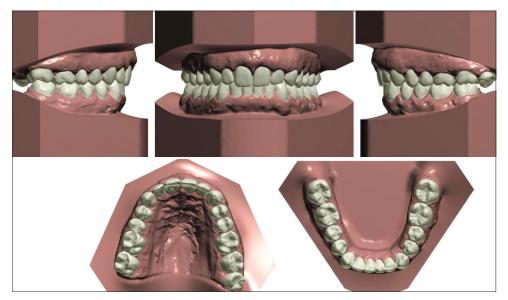

Figure 14: Final study models.

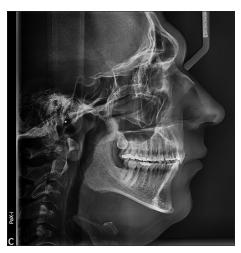

Figure 15: Post-treatment lateral X-ray.

sectors, had improved the dental class. The superimpositions confirmed the significant degree of intrusion of the upper and lower frontal sectors. Checkup at one month confirmed the stability of the results achieved [Figure 19].

# DISCUSSION

Although aligners were once limited to the treatment of cases of slight to moderate complexity,<sup>[24,25]</sup> over time, they have become far more clinically reliable and can now be used in certain complex cases.<sup>[26-29]</sup> In this scenario, it is interesting to underline that some significant differences between orthodontists and general dentists have emerged regarding the experience and case selection of clinicians using aligners in their clinical practice.<sup>[30,31]</sup> However, as the severity of the malocclusion increases, so does the number of aligners in the series, which tends to reduce predictability.<sup>[9]</sup> In such cases, "hybrid" approaches that combine aligners with different types of auxiliary may increase predictability.<sup>[18,19]</sup> For example, this case report documents the resolution of a case of severe deep bite by exploiting the potential of both aligner setup and skeletal anchorage. In this case, skeletal anchorage was used to improve the predictability of intrusion of the frontal sector, a notoriously unpredictable orthodontic movement.<sup>[10,15-17]</sup>.

This option was selected because the patient refused combined surgical and orthodontic treatment, which markedly increased the difficulties involved. Indeed, to correct the deep bite, it was necessary to level the Spee curve almost entirely via bodily intrusion of the lower frontal group, as extrusion of the premolar and molar sectors would have increased the divergence and further worsened the profile. This dual objective would be difficult to achieve via aligners alone<sup>[9,15-17]</sup> and it was therefore decided to exploit miniscrews for skeletal anchorage. In addition to providing an excellent outcome, this was expected to reduce treatment times.

Park and Kim<sup>[32]</sup> successfully used a different method for correcting deep bite, but in our case, the malocclusion was more severe, and the patient requested a treatment that would

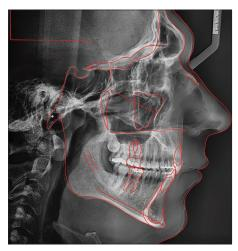

**Figure 16:** Post-treatment radiographs and cephalometric tracing, Post-treatment cephalometric tracing (red line).

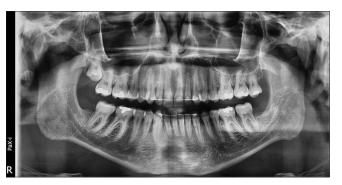

Figure 17: Post-treatment panoramic radiograph.

be as rapid and unobtrusive as possible. However, studies reported by Krieger *et al.* showed that overbite management by aligners alone requires overcorrection in the planning phase, and therefore a greater number of aligners in the series, and consequently an increase in treatment time.<sup>[17,19]</sup> To date, only a few studies<sup>[33,34]</sup> involving the use of miniscrews to intrude the lower frontal sector have been published, and among these, none have proposed a combined approach with aligners.

For the lower arch, our setup prescribed roughly 5.5 mm of intrusion and slight vestibularization of the frontal group. The ideal post-treatment proclination would have been greater than that planned in the setup, but this was limited in reality because the intrusion, aided by the miniscrews, would have provided a point of application of the vestibular intrusion force at the center of resistance of the frontal group, thereby considerably increasing the proclination tendency during treatment. This factor, associated with the amount of vestibularization provoked by the use of Class II elastics,<sup>[35]</sup> would have resulted in excessive proclination of the incisors and most likely opening spaces. Hence, a substantial amount of pure intrusion was planned as part of the setup, associated with a minimal amount of vestibularization for anchorage maintenance.

In order to best exploit the strategy provided for in the setup and reduce the risk of anchorage loss in the incisal sectors, the aligners would have to cover as much of the vestibular surface of the incisors and canines as possible. Therefore it was decided to apply the intrusive force directly to the aligners rather than the teeth to be intruded. This necessitated refinement of the gingival margins of the aligner and the application of buttons on the teeth. This was achieved via purpose-designed pliers (SmartPliers<sup>®</sup>), which are able to thermoform buttons in the required areas of the aligners; using this tool, it was also possible to vary the points of force application and the degree of tension in the elastics.

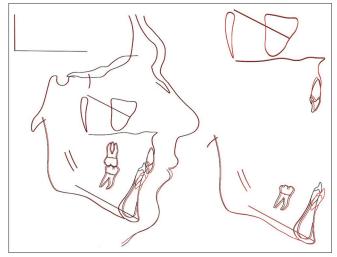

**Figure 18:** Superimpositions, Pre-treatment cephalometric tracing (black line), Post-treatment cephalometric tracing (red line).

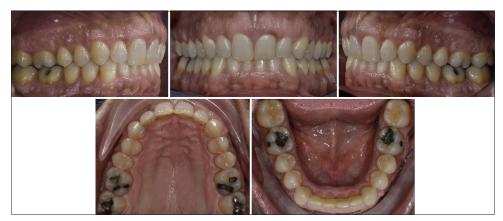

Figure 19: Intraoral photos at one year.

Thanks to a certain amount of lower incisor vestibularization, achieved through both intrusion and Class II elastics,<sup>[33]</sup> the lower lip prominence and therefore the profile improved. The combined use of aligners and miniscrews provided a rapid intrusion movement without unwanted side effects such as root resorption [Figure 17] or gingival inflammation. Moreover, as demonstrated by the superimpositions [Figure 18], a good amount of pure intrusion had been achieved. This type of orthodontic movement is difficult to achieve by means of aligners alone, which bring about deepbite correction predominantly via proclination of the lower incisors and intrusion of the upper frontal sector.<sup>[16]</sup>

When planning any treatment involving miniscrews, particular attention must be paid to their implantation sites.<sup>[36]</sup> In our case, self-tapping and self-threading miniscrews were inserted in areas with adherent gum, except for that between the 43 and 44, which was positioned more apically due to a paucity of interradicular space.

After three months, we decided to replace the miniscrews in the anterior area with miniscrews positioned between the premolars to reinforce the skeletal anchorage system. This, together with two 18  $\times$  25 SS sectional appliances, made the system more resistant and better able to withstand the intermittent forces exerted by the elastics. Indeed, the literature tells us that intermittent forces are poorly tolerated by orthodontic miniscrews, which rely solely on primary stability.<sup>[37]</sup>

As demonstrated by the superimpositions, the use of light Class II elastics, considerable intrusion, and stripping management resulted in dental movement, with no alterations to the basal bone. The hybrid aligner treatment was completed in only 20 steps per arch and nine months.

## CONCLUSION

It was not possible to achieve optimal esthetic and functional outcomes, as only combined surgery and orthodontics can provide full Class I and frontal sector torque correction. Nevertheless, our results show that with careful planning, temporary anchorage devices, and elastics, this hybrid aligner protocol can be used to correct deep bite.

#### **Ethical approval**

The Institutional Review Board approval is not required.

#### **Declaration of patient consent**

The authors certify that they have obtained all appropriate patient consent

#### Financial support and sponsorship

Nil.

#### **Conflicts of interest**

Dr. Luca Lombardo is on the Editorial Board of the Journal.

# Use of artificial intelligence (AI)-assisted technology for manuscript preparation

The authors confirm that there was no use of artificial intelligence (AI)-assisted technology for assisting in the writing or editing of the manuscript and no images were manipulated using AI.

#### REFERENCES

- 1. Jeremiah HG, Bister D, Newton JT. Social perceptions of adults wearing orthodontic appliances: A cross-sectional study. Eur J Orthod 2011;33:476-82.
- 2. Feu D, Catharino F, Duplat CB, Capelli Junior J. Esthetic perception and economic value of orthodontic appliances by lay Brazilian adults. Dental Press J Orthod 2012;17:102-14.
- 3. Lingenbrink JC, King G, Bollen AM, Hujoel P, Huang G, Orsini-Alcalde G. Quality of life comparison between clear removable and conventional orthodontics. J Dent Res

2002;81:434.

- Walton DK, Fields HW, Johnston WM, Rosenstiel SF, Firestone AR, Chirstensen JC. Orthodontic appliance preferences of children and adolescents. Am J Orthod Dentofac Orthop 2010;138:698.e1-12.
- Lombardo L, Arreghini A, Maccarrone R, Bianchi A, Scalia S, Siciliani G. Optical properties of orthodontic aligners-spectrophotometry analysis of three types before and after aging. Prog Orthod 2015;16:41.
- Colonna A, Siciliani G, Lombardo L. Orthodontic emergencies and perspectives during and after the COVID-19 pandemic: The Italian experience. Pesqui Bras Odontopediatria Clín Integr 2020;21:e0181.
- Lombardo L, Martines E, Mazzanti V, Arreghini A, Mollica F, Siciliani G. Stress relaxation properties of four orthodontic aligner materials: A 24-hour *in vitro* study. Angle Orthod 2016;87:11-8.
- 8. Lombardo L, Pepe F, Carlucci A, Cremonini F. A hybrid approach to clear aligner therapy in lower-incisor extraction cases. J Clin Orthod 2022;55:211-20.
- Rossini G, Parrini S, Castroflorio T, Deregibus A, Debernardi CL. Efficacy of clear aligners in controlling orthodontic tooth movement: A systematic review. Angle Orthod 2015;85:881-9.
- 10. Charalampakis O, Iliadi A, Ueno H, Oliver DR, Kim K. Accuracy of clear aligners: A retrospective study of patients who needed refinement. Am J Orthod Dentofacial Orthop 2018;154:47-54.
- 11. Lombardo L, Arreghini A, Ramina F, Huanca Ghislanzoni LT, Siciliani G. Predictability of orthodontic movement with orthodontic aligners: A retrospective study. Prog Orthod 2017;18:35.
- Kravitz ND, Kusnoto B, Agran B, Viana G. Influence of attachments and interproximal reduction on the accuracy of canine rotation with Invisalign A prospective clinical study. Angle Orthod 2008;78:682-7.
- 13. Grünheid T, Gaalaas S, Hamdan H, Larson BE. Effect of clear aligner therapy on the buccolingual inclination of mandibular canines and the intercanine distance. Angle Orthod 2016;86:10-6.
- 14. Houle JP, Piedade L, Todescan R Jr., Pinheiro FH. The predictability of transverse changes with Invisalign. Angle Orthod 2017;87:19-24.
- 15. Krieger E, Seiferth J, Saric I, Jung BA, Wehrbein H. Accuracy of Invisalign<sup>®</sup> treatments in the anterior tooth region. First results. J Orofac Orthop 2011;72:141-9.
- Papadimitriou A, Mousoulea S, Gkantidis N, Kloukos D. Clinical effectiveness of Invisalign<sup>®</sup> orthodontic treatment: A systematic review. Prog Orthod 2018;19:37.
- 17. Krieger E, Seiferth J, Marinello I, Jung BA, Wriedt S, Jacobs C, *et al.* Invisalign<sup>®</sup> treatment in the anterior region were the predicted tooth movements achieved? J Orofac Orthop 2012;73:365-76.
- Lombardo L, Colonna A, Carlucci A, Oliverio T, Siciliani G. Class II subdivision correction with clear aligners using intermaxilary elastics. Prog Orthod 2018;19:32.
- Lombardo L, Carlucci A, Maino BG, Colonna A, Paoletto E, Siciliani G. Class III malocclusion and bilateral cross-bite in an adult patient treated with miniscrew-assisted rapid palatal expander and aligners. Angle Orthod 2018;88:649-64.
- Khosravi R, Cohanim B, Hujoel P, Daher S, Neal M, Liu W, *et al.* Management of overbite with the Invisalign appliance. Am J Orthod Dentofacial Orthop 2017;151:691-9.e2.

- 21. Liu Y, Hu W. Force changes associated with different intrusion strategies for deep-bite correction by clear aligners. Angle Orthod 2018;88:771-8.
- 22. Björk A, Skieller V. Growth of the maxilla in three dimensions as revealed radiographically by the implant method. Br J Orthod 1977;4:53-64.
- 23. Björk A. Prediction of mandibular growth rotation. Am J Orthod 1969;55:585-99.
- 24. Phan X, Ling PH. Clinical limitations of Invisalign. J Can Dent Assoc 2007;73:263-6.
- 25. Vlaskalic V, Boyd R. Orthodontic treatment of a mildly crowded malocclusion using the Invisalign system. Aust Orthod J 2001;17:41-6.
- 26. Womack WR. Four-premolar extraction treatment with Invisalign. J Clin Orthod 2006;40:493-500.
- 27. Arveda N, Colonna A, Siciliani G, Lombardo L. Class III correction using clear aligners, sectional wires, and miniscrew anchorage. J Clin Orthod 2023;57:54-62.
- 28. Arveda N, Colonna A, Palone M, Lombardo L. Aligner hybrid orthodontic approach to treat severe transverse divergence in an adolescent girl: A case report. Int Orthod 2022;20:100686.
- 29. Boyd RL. Esthetic orthodontic treatment using the Invisalign appliance for moderate to complex malocclusions. J Dent Ed 2008;72:948-67.
- Heath EM, English JD, Johnson CD, Swearingen EB, Akyalcin S. Perceptions of orthodontic case complexity among orthodontists, general practitioners, orthodontic residents, and dental students. Am J Orthod Dentofacial Orthop 2017;151:335-41.
- D'Apuzzo F, Perillo L, Carrico CK, Castroflorio T, Grassia V, Lindauer SJ, *et al.* Clear aligner treatment: Different perspectives between orthodontists and general dentists. Prog Orthod 2019;20:10.
- 32. Park JH, Kim TW. Deep-bite correction using a clear aligner and intramaxillary elastics. J Clin Orthod 2009;43:152-7.
- 33. Park HK, Sung EH, Cho YS, Mo SS, Chun YS, Lee KJ. 3-D FEA on the intrusion of mandibular anterior segment using orthodontic miniscrews. Korean J Orthod 2011;41:384-98.
- 34. Ishihara Y, Kuroda S, Sugawara Y, Balam TA, Takano-Yamamoto T, Yamashiro T. Indirect usage of miniscrew anchorage to intrude overerupted mandibular incisors in a Class II patient with a deep overbite. Am J Orthod Dentofacial Orthop 2013;143:S113-24.
- Janson G, Sathler R, Fernandes TM, Branco NC, Freitas MR. Correction of class II malocclusion with class II elastics: A systematic review. Am J Orthod Dentofac Orthop 2013;143:383-92.
- 36. Del Castillo Mcgrath MG, Araujo-Monsalvo VM, Murayama N, Martínez-Cruz M, Justus-Doczi R, Domínguez-Hernández VM, *et al.* Mandibular anterior intrusion using miniscrews for skeletal anchorage: A 3-dimensional finite element analysis. Am J Orthod Dentofacial Orthop 2018;154:469-76.
- Park HS, Jeong SH, Kwon OW. Factors affecting the clinical success of screw implants used as orthodontic anchorage. Am J Orthod Dentofacial Orthop 2006;130:18-25.

How to cite this article: Arveda N, Colonna A, Siciliani G, Lombardo L. Non-surgical treatment of a severe deep bite with aligners and miniscrew: A hybrid approach. APOS Trends Orthod. 2024;14:130-8. doi: 10.25259/ APOS\_187\_2023