www.apospublications.com





Case Report

APOS Trends in Orthodontics



Article in Press

Roll, pitch, and yaw control using targeted mechanics in clear aligner therapy – A case report

Waddah Sabouni¹, Heba M. Al-Ibrahim²

¹Department of Orthodontic, Bandol Rivage Orthodontie, Sanary-sur-mer, Provence-Alpes-Côte d'Azur, France, ²Department of Orthodontic, Invisalign Center, Dubai, United Arab Emirates.



*Corresponding author: Waddah Sabouni, Department of Orthodontic, Bandol Rivage Orthodontie, Sanary-sur-mer, Provence-Alpes-Côte d'Azur, France.

wsabounipublications@gmail. com

Received: 28 September 2024 Accepted: 29 October 2024 EPub Ahead of Print: 11 December 2024 Published:

DOI 10.25259/APOS_256_2024

Quick Response Code:





ABSTRACT

This case report illustrates the successful use of clear aligner therapy (CAT) in the esthetic correction of a posterior crossbite and crowding in an adult patient. A 33-year-old male presented with a unilateral crossbite on the right side, extending from the first premolar to the second molar, alongside class III molar relationships and bilateral class I canine relationships. The patient exhibited normal overjet, shallow overbite, and mild crowding in both lower and upper dental arches. Traditional fixed appliances were declined in favor of clear aligners. Treatment objectives were focused on correcting the posterior crossbite and achieving an esthetically pleasing outcome with minimal adverse movements. The treatment required correcting malocclusion in all three planes of space - correcting a roll, pitch, and yaw defect by strategic attachment placement, auxiliaries, and careful staging of mesialization and distalization movements. The treatment was completed within 14.5 months, achieving the desired functional and esthetic results. This case demonstrates that clear aligners, when combined with targeted mechanics and staging, can effectively manage complex malocclusions such as posterior crossbite and occlusal cants within a similar timeframe to traditional braces, with a high degree of predictability and patient satisfaction.

Keywords: Clear aligners, Invisalign, Attachment geometry, Staging, Adult orthodontics, 3D control, Crossbite, Roll pitch and yaw, Mesialization, Distalization

INTRODUCTION

Clear aligners have become a popular treatment alternative for adult patients seeking an effective and esthetic alternative to traditional orthodontic appliances.^[1-3] In addition to the advantages of clear aligners in providing esthetics and comfort to the patients, they enable control of the force system by utilizing planning software and advanced algorithms.^[1] However, the orthodontic treatment using clear aligners is not limited to moving teeth digitally.^[4] The dental movements resulting from the clear aligners are mechanical movements that release different forces depending on the severity and type of malocclusion, requiring careful pre-planning.^[2-4] Improvements and innovations added to the clear aligners, most notably the optimized attachments and customized grading, have increased the precision of tooth movements and provided a wider and more efficient range of orthodontic force delivery.^[1,5] Auxiliary methods, such as elastics and partial fixed appliances, contribute to applying adjunctive biomechanics, which lead to more precise control of individual tooth movements and increase the predictability of orthodontic treatment results when using clear aligners.^[6]

This is an open-access article distributed under the terms of the Creative Commons Attribution-Non Commercial-Share Alike 4.0 License, which allows others to remix, transform, and build upon the work non-commercially, as long as the author is credited and the new creations are licensed under the identical terms. ©2024 Published by Scientific Scholar on behalf of APOS Trends in Orthodontics

Ackerman et al. introduced the aeronautical terms "roll, pitch, and yaw" to describe three-dimensional orthodontic problems in spatial planes.^[7] With the advent of 3D records, this classification gains importance in analyzing malocclusion deviations across all planes. Much like an airplane, which can move along three planes (front/back, side-to-side, and up/down) and rotate around three axes (horizontal, axial, vertical), the dentition and jaws require a complete description of orientation in space.^[7] Roll describes the tipping of the occlusal plane from side to side, pitch refers to its upward or downward tilt in the anterior or posterior regions, and yaw denotes rotation around a vertical axis.^[7] These descriptors allow for a more precise analysis of midline deviations, canting, and asymmetries, especially in complex malocclusions involving unilateral Class II or III relationships and crossbites.^[7] The inclusion of yaw, previously omitted due to the lack of detection in clinical records, now offers a more comprehensive approach with 3D imaging technologies.^[7]

Dentoalveolar expansion is a widely used treatment for maxillary transverse deficiencies with "yaw defects" but must be approached with caution to avoid adverse biological effects.^[7-10] Unintended consequences such as gingival recession, alveolar bone deformities (fenestrations and dehiscence), and root resorption have been documented.^[8-10] Research suggests that the effectiveness of maxillary expansion decreases as the amount of expansion increases.^[10-12] During expansion, posterior teeth undergo both tipping and bodily movement, with tooth inclination increasing proportionally to the degree of expansion.^[10-12] Studies also show that many patients develop dehiscences and experience reductions in buccal bone thickness following maxillary expansion.^[9,13,14] Therefore, a thorough periodontal evaluation, ideally using cone-beam computed tomography (CBCT), is crucial before initiating treatment.^[13,15] CBCT is particularly useful for detecting bone and periodontal defects, especially in adult patients, allowing for better treatment planning and prevention of complications.[13,15]

This article highlights the potential of expansion using clear aligner therapy (CAT) with a precise CBCT evaluation integrated with treatment planning software. In addition, it illustrates satisfying results using an efficacious protocol and precise planning of the staging, the attachments and auxiliary means in correcting a posterior crossbite accompanied by mild crowding in an adult individual.

CASE REPORT

Case history

A 33-year-old male patient came to the clinic with the main complaint of posterior crossbite and crowded anterior teeth. There was no family, genetic, or medical history, and the patient did not undergo any previous orthodontic treatment.

Clinical findings

Extraoral examination revealed facial symmetry with an increased lower facial third in the vertical plane. The upper dental midline coincided with the facial midline, the smile line was high with increased gingival show, and the smile arch was reversed. The profile was concave with a normal clinical the Frankfort-mandibular plane angle (FMA) and retrusive upper and lower lips. On intraoral examination, it was detected a unilateral crossbite on the right side, extending from the first premolar to the second molar, class III molar relationships, class I canine relationships, bilaterally, normal overjet of 1.4 mm; shallow overbite of 1.7 mm; and deviation of the lower dental midline from the upper one by about 2 mm to the right side. Both upper and lower arches were ovoid. Tooth size-arch length discrepancy analysis revealed a mild crowding of 1.5 mm on the upper dental arch and 1.5 mm on the lower dental arch [Figure 1]. Oral health was good, and no parafunctional habits were recorded.

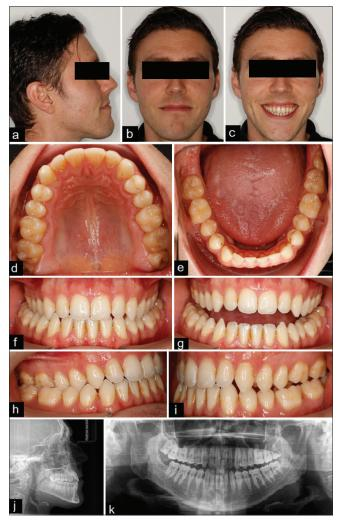

Figure 1: (a-i) Pre-treatment extraoral and intraoral photos. (j-k) Pre-treatment panoramic radiograph and lateral cephalometric

Radiographic diagnostic assessment

The panoramic radiograph showed full dentition except for the right lower third molar, with no bony or periapical lesions or temporomandibular joint (TMJ) disorders [Figure 1]. Cephalometric analysis [Table 1] demonstrated

Table 1: Cephalometric analysis pre-and post-treatment.									
Parameter		Pre-treatment	Post-treatment						
Skeletal									
1	SNA	73	73						
2	SNB	75	74						
3	ANB	-2	-1						
4	SNPg	77	77						
5	SN/FH	11	11						
6	NL/NSL	8	8						
7	ML/NSL	38	38						
9	Bjork	402	402						
Dental									
10	U1-NL- ANGULAR	103	101						
11	U1-NA-ANGULAR	26	22						
12	L1-ML- ANGULAR	92	87						
13	L1-NB-ANGULAR	29	24						
14	U1/L1	127	134						

SNA: the angle between the sella-nasion (SN) plane and the nasion-point. A plane, SNB: the angle between the sella-nasion (SN) plane and nasion-point. B plane, ANB: the difference between SNA and SNB, SNPg: the angle between the sella-nasion (SN) plane and nasion-point. Pog plane, SN/FH: the angle between the sella-nasion (SN) plane and the Frankfort horizontal (FH) plane, NL/NSL: the angle between nasal line (NL) and the cranial base line (NSL), ML/NSL: the angle between the mandibular plane (ML) and the cranial base line (NSL), U1-NL: the angle between the longitudinal axis of the upper incisors and the nasal line (NL), L1-ML: the angle between the longitudinal axis of the lower incisors and mandibular plane (ML), L1-NB: the angle btween the longitudinal axis of the lower incisors and the nasion-point. B line, U1/ L1: the angle btween the longitudinal axis of the upper incisors and the longitudinal axis of the lower incisors. a skeletal class III pattern with a negative The ANB angle is the difference between SNA (sella-nasion to A point) and SNB (sella-nasion to B point) with a slight vertical growth pattern. Dentally, the upper incisors were normally positioned, while the lower incisors were slightly retroclind with a slightly increased interincisal angle. The CBCT integrated within ClinCheck Pro 6.0 software demonstrated the possibility of posterior dentoalveolar expansion without the formation of fenestration or loss of bone support [Figure 2].

Treatment objectives and treatment plan

The treatment objectives included correcting the posterior crossbite, the mild crowding on both arches, the posterior open bite, and the lower midline deviation, and achieving bilateral class I canines and molars relationships with an optimal smile arch and lip line. The preferred treatment method was Invisalign aligners therapy (Align Technology Inc, Santa Clara, CA, USA). It was planned to correct the unilateral crossbite by applying cross-elastics and solve the mild crowding and the lower midline deviation by sequential distalization of the left lower teeth after extraction of the lower left third molar, aided by the application of class III intermaxillary elastics. In addition, the cant correction was planned using intra-maxillary elastics applied between two palatal and buccal mini screws on the left side of the upper jaw. All procedures were carried out in compliance with the ethical principles established in the Declaration of Helsinki.

Therapeutic intervention

Before orthodontic treatment began, the patient was referred to a surgeon to extract the lower left third molar. The treatment consisted of two phases where virtual setup in

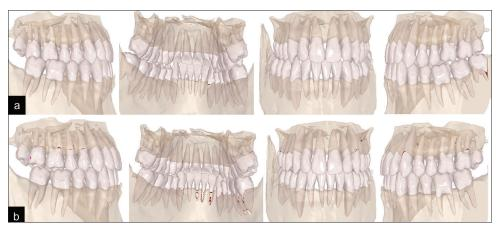

Figure 2: (a) Pre-expansion assessment using CBCT integrated with ClinCheck. (b) Post-expansion assessment using CBCT integrated with ClinCheck.

both occlusion and occlusal views and the tooth movement tables are shown in [Figures 3 and 4]. The virtual setup of ClinCheck Pro 6.0 software in the first phase assumed 42 aligners per arch, where 38 aligners were used for lower molar distalization and upper molar mesialization. In the lower arch, sequential distalization of the left lower teeth and sequential mesialization of the left upper teeth were planned to correct the lower midline deviation and achieve a class I molar relationship and optimal overbite. It was planned to place optimized attachments on most teeth, with vertical 3-mm rectangular ones on the lower left molars and the left upper first molar, to achieve body movements and avoid tipping. The attachments were placed on the labial surfaces of the teeth (upper attachments: #14, #13, #12, #11, #21, #22, #23, #24, #25, #26; lower attachments: #37, #36, #35, #34, #33, #32, #43, #47). 0.2 mm interproximal enamel stripping of the anterior incisors was applied. Metal buttons were placed on the upper teeth (palatally: #16, #15, #14, buccally: #26) and on the buccal surface of the lower teeth (#46, #45, #44) [Figure 3].

Cross-elastics (1/8 inch, medium force 4.5 oz) were used between each upper tooth (#16, #15, #14) and its

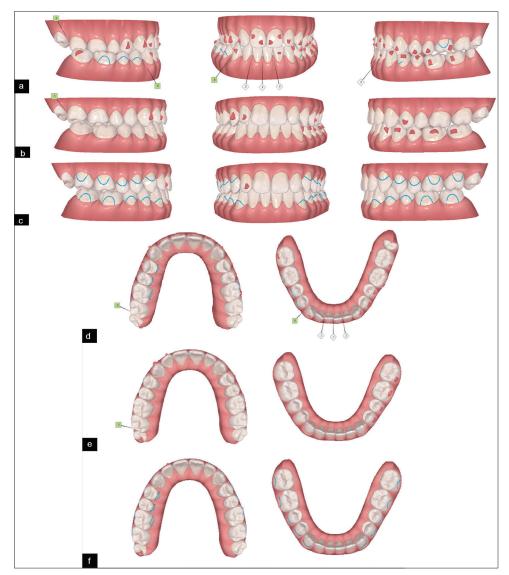

Figure 3: (a-c) Virtual setup on the ClinCheck^m software (occlusion views): a: at the beginning of the first phase (including 42 aligners; 0.2 mm interproximal enamel stripping between the lower incisors), b: At the beginning of the second phase (including 22 aligners), c: at the end of the treatment. (d-f) Virtual setup on the ClinCheck^m software (occlusal views): d: at the beginning of the first phase (including 42 aligners; 0.2 mm interproximal enamel stripping between the lower incisors), e: At the beginning of the second phase (including 22 aligners), f: at the end of the treatment.

					10000	1000	1.00						10101				
		1.8	1.7	1.6	1.5	1.4	1.3	1.2	1.1	2.1	2.2	2.3	2.4	2.5	2.6	2.7	2.8
Extrusion/Intrusion, mm	. 🌵		0.21	0.3 E	0.1 E	0.21		0.9 E	0.7 E	0.8 E	0.9 E	0.41	0.3 I	0.3 E	1.0 E	0.1 E	
Relative Ext/Int, mm		0.1 E	1.61	1.01	0.41	1.11	0.11	0.5 E	0.3 E	0.3 E	0.5 E	0.61	0.81	0.21	0.7 E	0.3 E	0.4 E
Translation, B/L, mm	1	0.1 L	2.3 B	2.1 B	1.7 B	2.1 B	0.2 B	0.7 B	0.7 B	0.8 B	0.2 B	0.4 B	0.7 B	0.8 B	0.6 B	0.4 B	0.5 L
Translation, M/D, mm		0.3 M	0.1 M	0.3 M		0.2 D	0.3 D	0.2 D	0.6 D	0.7 M	0.9 M	1.0 M	1.1 M	1.1 M	1.1 M	1.2 M	1.1 M
Rotation, *	*	0.2 D	6.7 M	4.6 M	3.4 D	8.4 M	25.7 M	4.3 M	0.5 M	0.9 D	3.2 M	10.0 M	9.3 M	2.9 M	2.1 M	1.7 M	0.1 D
Angulation, *	())	0.2 D	6.4 D	2.6 D	0.8 M	0.4 M	2.3 D	2.0 M	4.2 D	2.2 D	4.0 M	0.8 D	0.3 M	0.4 M	0.5 D	1.8 D	0.1 D
Inclination, *	\mathbf{A}	0.1 L	10.5 B	11.7 B	3.7 B	10.1 B	0.6 B	4.1 B	3.0 B	3.2 B	4.1 B	1.3 B	8.9 B	9.6 B	2.9 B	1.2 L	0.1 L
a Oupper O Lower Tooth basis O Crown O Root																	
Footh movements table																	ē >
		1.8	1.7	1.6	1.5	1.4	1.3	1.2	1.1	2.1	2.2	2.3	2.4	2.5	2.6	2.7	2.8
Extrusion/Intrusion, mm	•	0.5 E		0.1 E	0.4 E	0.2 E	0.31	0.5 E	0.1 E	0.1 E	0.1 E	1.31	1.01	0.71	0.81	0.81	0.1 E
Relative Ext/Int, mm	0	0.4 E	0.5 E	0.4 E	0.4 E	0.4 E	0.31	0.6 E			0.1 E	1.31	1.21	0.91	1.11	0.81	0.11
Translation, B/L, mm	1	0.2 L	0.2 L	0.3 L		0.4 L	0.1 B	0.3 L	0.1 B	0.1 B		0.3 B	0.1 B		0.4 B	0.2 B	0.1 B
Translation, M/D, mm	-	0.1 M	0.1 M	0.1 M	0.1 M	0.1 M		0.1 M	0.2 M	0.2 D	0.1 D	0.1 M	0.1 M	0.1 D			0.2 D
Rotation, *	+	2.0 M	0.1 D	1.0 D	0.7 M	1.3 M	6.8 M	7.7 M	1.1 D	0.3 D	4.2 M	4.4 M	1.7 M	1.1 M	0.7 D	0.3 M	0.8 D
Angulation, *	(1)	0.6 D	0.3 D	0.4 D	0.4 M	0.5 M	0.2 M	3.2 M	0.2 D	2.1 D	0.5 M	0.3 D	1.9 D	4.2 D	5.3 D	1.1 M	0.5 M
Inclination, *	٨	2.2 B	5.7 L	2.6 L	1.7 L	1.1 L	0.3 L	1.4 L		0.2 B	0.9 B	0.2 B	4.9 B	4.6 B	3.5 B		2.4 B
O Upper O Lowe	er												Т	ooth ba	sis 💿	Crown	O Roo

Figure 4: (a) Tooth movement table on the ClinCheck[™] software at the first phase. (b) Tooth movement table on the ClinCheck[™] software at the second phase. M/D: Mesial/Distal, B/L: Buccal/Lingual, Ext/Int: Extrusion, Intrusion.

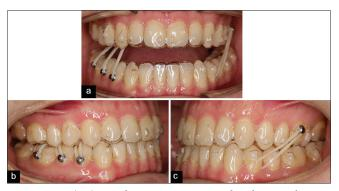

Figure 5: (a-c) Mid-treatment intraoral photos showing intermaxillary elastics.

corresponding lower tooth (#46, #45, #44) to correct the crossbite. In addition, class III elastics (3/16-inch, medium force 4.5 oz) were applied from a hook on the left lower canine to a button on the buccal surface of the left upper first molar to assist sequential distalization and mesialization movements [Figure 5]. Extraoral and intraoral photographs at the end of the first phase are shown in [Figure 6]. Twentytwo aligners were used in the second phase, where only 8 attachments were placed on the labial surfaces of the teeth (upper attachments: #13, #12, #24; lower attachments: #37, #36, #35, #34, #33) [Figure 3]. Two mini-screws (8 mm × 1.4 mm) were placed between the upper left canine and first premolar buccally and between the upper left first and second premolar palatally, and the patient was asked to apply 1/4 inch, medium force 4.5 oz elastic between the mini-screws to correct the occlusal canting on the left side [Figure 7]. Starting from the 14th aligners, all attachments

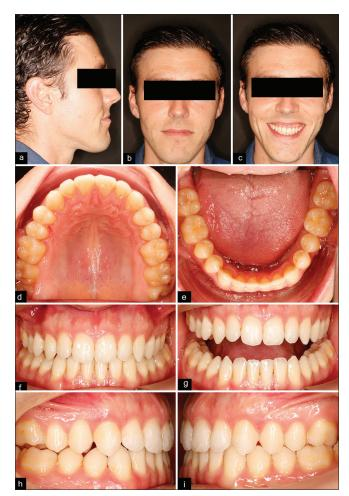

Figure 6: (a-i) Extraoral and intraoral photos at the end of the first phase.

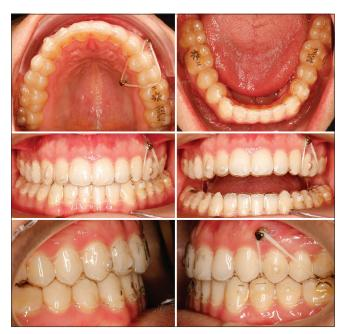

Figure 7: Mid-treatment intraoral photographs at the second phase showing canting correction.

were removed except for #12, and metal buttons were added to the labial surfaces of the teeth (upper: #17, #16, #14, #24, #25, #26; lower: #37, #36, #35, #34, #44, #46, 47) and only one button was added on the palatal surface of the tooth #27. Vertical elastics (1/8 inch, medium force 4.5 oz) were used between each upper tooth (#17, #16, #14, #24, #25, #26) and its corresponding lower tooth (#36, #35, #34, #44, #46, 47) to settle the bite. In addition, cross-elastics (1/8 inch, medium force 4.5 oz) were used between the palatal button on #27 and the buccal button on #37 to correct the crossbite. The patient was asked to wear the aligners and elastics for 22 h a day and to replace the aligners weekly.

Treatment outcomes and follow-ups

Overall, treatment time was 14.5 months of active treatment. The treatment was conducted in two phases. Records at the end of the treatment show that the desired objectives have been successfully achieved, as demonstrated in [Figure 8]. The unilateral expansion period was about 9.5 months and was achieved in the first phase, where 42 aligners were used as intended by ClinCheck. The patient's smile was improved to achieve an ideal smile arc and reduced gingival exposure without occlusal canting. The intraoral records show that the upper and lower dental arches were aligned perfectly with class I relationship bilaterally and no crossbites. The overjet and overbite were satisfactory with coincident dental midlines.

The panoramic radiograph at the end of the treatment indicated satisfactory parallelism of the roots without

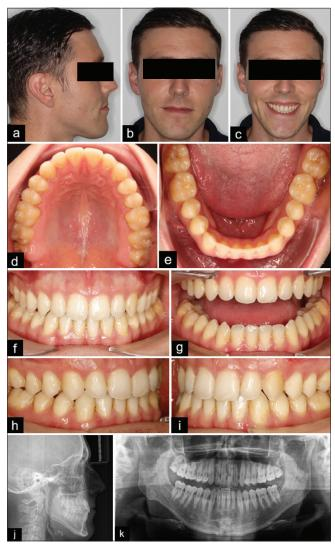

Figure 8: (a-i) End of treatment records: Extraoral and intraoral photos. (j-k) End of treatment records: Panoramic radiograph and lateral cephalometric radiograph.

any noted resorption. Digital model and cephalometric superimpositions reveal the uprighting of the lower and upper molars with slight retraction of the lower incisors. There was distalization of the lower left molars with mild extrusion, mesialization of the upper left molars, lingual movements of the lower right posterior teeth, and buccal movement of the upper right posterior teeth due to the application of the cross elastics [Figures 9 and 10]. The patient did not experience or report any negative effects. The patient was very pleased with the result of the treatment and noted improved smile appearance and increased comfort while biting and chewing. The patient was provided with Vivera as removable retainers for retention, and [Figure 11] shows the follow-up intraoral records, which revealed stable treatment outcomes.

DISCUSSION

The current case report aims to explain the treatment of a "roll, pitch, and a yaw defect" that manifested in a unilateral crossbite, occlusal cant, and a reversed smile line. Intraorally, he presented with dental crowding in an adult patient who opted for clear aligners as an esthetic alternative treatment option to traditional braces. There is still a debate regarding the effectiveness of clear aligners in treating moderate and severe cases of malocclusion. In addition, the number of published papers on the effects of using clear aligners to perform dentoalveolar expansion is still low, as most scientific evidence is focused on the effect of traditional expanders or fixed appliances on the alveolar bone.^[16-18]

In adult patients, there are numerous therapeutic techniques have been suggested in scholarly literature for treating

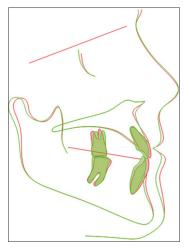

Figure 9: Superimposition of pre and post lateral cephalometric radiographs. Red pre-treatment and Green post treatment.

crossbites.^[10,11,16,17] CAT used for dentoalveolar expansion have been used either alone,^[19] with auxiliaries such as intermaxillary elastics,^[20] or in combination with some other appliances as a miniscrew-assisted rapid palatal expander.^[21] Using intermaxillary elastics in conjunction with clear aligners enabled the correction of unilateral crossbite within a time frame comparable to that of the fixed appliances. This offered the patient an esthetic and comfortable treatment targeted alternative to fixed vestibular appliances.^[22]

Clinical trials have shown that using clear aligners in expanding the upper dental arch created buccal tipping of the posterior teeth, extrusion, and lingual tipping of the incisors when expanding the upper dental arch.^[10,23,24] The conclusions drawn by Grünheid et al. and Zhou and Guo reported that clear aligners could lead to an increase in interarch width, and the expansion was primarily accomplished through a combination of buccal bodily translation and tipping of the posterior teeth.^[10,25] This report aims to underscore the importance of evaluating bone thickness before initiating expansion with clear aligners to prevent alveolar bone fenestrations and dehiscence, which can compromise periodontal health and reduce bony support. The use of CBCT integrated with ClinCheck Pro 6.0 is recommended to assess the feasibility of expansion with Invisalign aligners. In the present case, the buccal inclination of the upper right molars and first premolars ranged from 10° to 11.5°, which was optimal given the initial lingual angulation of these crowns. Conversely, the second upper premolar showed only a 3.7° buccal inclination, while the lower right first and second molars had minimal lingual inclinations of 4.2° and 1°, respectively. This highlights the critical need for pretreatment adjustment of tooth tip and torque, based on the axis and position of the teeth, before starting orthodontic correction. Notably, no lingual inclination was observed in the upper incisors, likely due to the careful pre-planning of

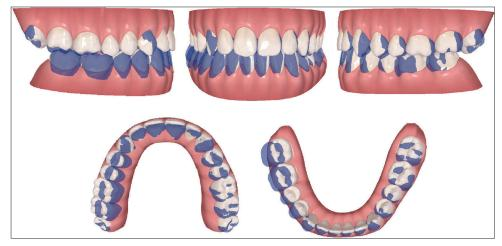

Figure 10: Superimposition of the digital models at the first phase by the ClinCheck software.

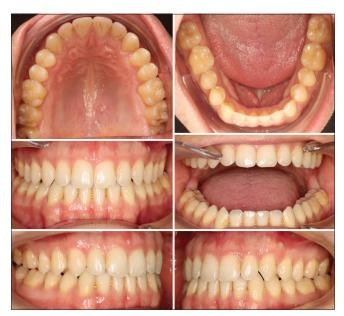

Figure 11: Intraoral photographs of the follow-up and retention period.

attachment geometry and torque compensation. Specifically, a buccal inclination of 3°–4° was incorporated into the upper incisors' treatment plan.

According to Morales-Burruezo *et al.*'s study, dentoalveolar expansion was more effective in the premolar region compared to the second molar region.^[20] However, in the current case, expansion proved effective in both the premolar and molar regions, with slightly greater expansion values observed in the second molar region (buccal translation: 2.3 mm, 2.1 mm, 1.7 mm, and 2.1 mm for #17, #16, #15, and #14, respectively) [Figure 2]. This observed variation can potentially be attributed to the fact that 90.4% of the patients included in the Morales-Burruezo *et al.*^[20] study had already exhibited correct positioning of their second molars, rendering the necessity for expansion insignificant.

Distalization conducted in this case was 1.8 mm and 1.6 mm for the second and first lower left molars, respectively. These values are consistent with the average distalization measurements reported in a recent systematic review, which indicated that clear aligners were efficacious in distalizing lower molars by approximately 2-3 mm with high patient compliance rates.^[26] Moreover, several articles have emphasized how staging improves the predictability of mesialization and distalization movements.^[12,27-29] This strategy was also applied in a recent case to perform sequential mesialization and distalization using 38 aligners to achieve the most predictable movements. In addition, attachments were strategically placed on most teeth to improve movement control and axis alignment, enhancing the predictability of tooth movement. Various attachment designs and angulations were selected, including vertical

attachments positioned on the mesial side of the lower left molars to control tipping, prevent mesial rotation, and facilitate bodily movement during distalization.

CONCLUSION

A comprehensive diagnosis is essential when determining the appropriate treatment for maxillary constriction. Evaluating the feasibility of both dentoalveolar and skeletal expansion before treatment is critical. Clear aligners, such as Invisalign, offer a viable option for addressing maxillary dentoalveolar constriction. The integration of CBCT with ClinCheck Pro 6.0 enhances diagnostic accuracy, aiding in precise treatment planning. In this case, the use of aligners demonstrated effective expansion through accurate attachment placement, auxiliary techniques, and careful staging of mesialization and distalization movements. This approach allows for the correction of complex orthodontic issues, including roll, pitch, and yaw deviations, with minimal unwanted tooth movements. Aligners with adjuncts, when smartly planned and staged, provide a predictable and efficient solution for correcting 3D non-skeletal conditions in a time frame that may be comparable to traditional braces. However, further research is necessary to refine our understanding of nonsurgical expansion in non-growing adults and improve the predictability of outcomes across all three planes of space.

Data availability statement

The data used to support the findings of this study are included in the article.

Ethical approval

Institutional Review Board approval is not required.

Declaration of patient consent

The authors certify that they have obtained all appropriate patient consent.

Financial support and sponsorship

Nil.

Conflicts of interest

There are no conflicts of interest.

Use of artificial intelligence (AI)-assisted technology for manuscript preparation

The authors confirm that there was no use of artificial intelligence (AI)-assisted technology for assisting in the

writing or editing of the manuscript, and no images were manipulated using AI.

REFERENCES

- Caruso S, De Felice ME, Valenti C, Pagano S, Caruso S, Gatto R, et al. An evaluation of the Invisalign[®] Aligner Technique and consideration of the force system: A systematic review. Syst Rev 2024;13:43.
- Bichu YM, Weir T, Zou B, Adel S, Vaid NR. Clear aligner therapy concerns: Addressing discrepancies between digitally anticipated outcomes and clinical ground realities. Turk J Orthod 2024;37:130-9.
- 3. Upadhyay M, Arqub SA. Biomechanics of clear aligners: Hidden truths & first principles. J World Fed Orthod 2022;11:12-21.
- 4. Vaiid N. The emperor's new clothes! APOS Trends Orthod 2019;9:1-3.
- Haouili N, Kravitz ND, Vaid NR, Ferguson DJ, Makki L. Has Invisalign improved? A prospective follow-up study on the efficacy of tooth movement with Invisalign. Am J Orthod Dentofacial Orthop 2020;158:420-5.
- Vaid NR, Sabouni W, Wilmes B, Bichu YM, Thakkar DP, Adel SM. Customized adjuncts with clear aligner therapy: "The Golden Circle Model" explained! J World Feder Orthod 2022;11:216-25.
- Ackerman JL, Proffit WR, Sarver DM, Ackerman MB, Kean MR. Pitch, roll, and yaw: Describing the spatial orientation of dentofacial traits. Am J Orthod Dentofacial Orthop 2007;131:305-10.
- 8. Bahammam M, El-Bialy T. Comparison of alveolar bone thickness and height after slow expansion using quad-helix or clear aligners. Saudi Dent J 2023;35:255-62.
- Figueiredo MA, Romano FL, Feres MF, Stuani MB, Ferreira JT, Nahás AC, *et al.* Maxillary alveolar bone evaluation following dentoalveolar expansion with clear aligners in adults: A cone-beam computed tomography study. Korean J Orthod 2023;53:264-75.
- 10. Zhou N, Guo J. Efficiency of upper arch expansion with the Invisalign system. Angle Orthod 2020;90:23-30.
- 11. Lione R, Paoloni V, Bartolommei L, Gazzani F, Meuli S, Pavoni C, *et al.* Maxillary arch development with Invisalign system. Angle Orthod 2021;91:433-40.
- Martínez-Lozano D, Castellanos-Andrés D, López-Jiménez AJ. Staging of orthodontic tooth movement in clear aligner treatment: Macro-staging and micro-staging-a narrative review. Appl Sci 2024;14:6690.
- Morais JF, Melsen B, de Freitas KM, Castello Branco N, Garib DG, Cattaneo PM. Evaluation of maxillary buccal alveolar bone before and after orthodontic alignment without extractions: A cone beam computed tomographic study. Angle Orthod 2018;88:748-56.
- 14. Santucci V, Rossouw PE, Michelogiannakis D, El-Baily T, Feng C. Assessment of posterior dentoalveolar expansion with Invisalign in adult patients. Int J Environ Res Public Health 2023;20:4318.
- 15. Matsumoto K, Sherrill-Mix S, Boucher N, Tanna N. A conebeam computed tomographic evaluation of alveolar bone

dimensional changes and the periodontal limits of mandibular incisor advancement in skeletal Class II patients. Angle Orthod 2020;90:330-8.

- Inchingolo AM, Patano A, De Santis M, Del Vecchio G, Ferrante L, Morolla R, *et al.* Comparison of different types of palatal expanders: Scoping review. Children (Basel) 2023;10:1258.
- 17. Ke Y, Zhu Y, Zhu M. A comparison of treatment effectiveness between clear aligner and fixed appliance therapies. BMC Oral Health 2019;19:24.
- Alsayegh E, Balut N, Ferguson DJ, Makki L, Wilcko T, Hansa I, et al. Maxillary expansion: A comparison of damon selfligating bracket therapy with MARPE and PAOO. Biomed Res Int 2022;2022:1974467.
- 19. Galluccio G, De Stefano AA, Horodynski M, Impellizzeri A, Guarnieri R, Barbato E, *et al*. Efficacy and accuracy of maxillary arch expansion with clear aligner treatment. Int J Environ Res Public Health 2023;20:4634.
- 20. Morales-Burruezo I, Gandía-Franco JL, Cobo J, Vela-Hernández A, Bellot-Arcís C. Arch expansion with the Invisalign system: Efficacy and predictability. PLoS One 2020;15:e0242979.
- 21. Lombardo L, Carlucci A, Maino BG, Colonna A, Paoletto E, Siciliani G. Class III malocclusion and bilateral cross-bite in an adult patient treated with miniscrew-assisted rapid palatal expander and aligners. Angle Orthod 2018;88:649-64.
- 22. Lee W, Vaid N. Incognito[™] lite lingual orthodontic appliance: enhancing the scope of targeted mechanics with customized computer-aided design/computer-aided manufacturing therapy. APOS Trends Orthod 2015;5:120-3.
- 23. Cattaneo PM, Dalstra M, Melsen B. The finite element method: A tool to study orthodontic tooth movement. J Dent Res 2005;84:428-33.
- 24. Zhang Y, Hui S, Gui L, Jin F. Effects of upper arch expansion using clear aligners on different stride and torque: A threedimensional finite element analysis. BMC Oral Health 2023;23:891.
- 25. Grünheid T, Loh C, Larson BE. How accurate is Invisalign in nonextraction cases? Are predicted tooth positions achieved? Angle Orthod 2017;87:809-15.
- 26. Padmanabhan A, Khan Y, Lambate V, Ushanandhini K, Naveed N, Singh M, *et al.* Efficacy of clear aligners in treating class III malocclusion with mandibular molar distalization: A systematic review. Cureus 2023;15:e48134.
- 27. Mehta S, Patel D, Yadav S. Staging orthodontic aligners for complex orthodontic tooth movement. Turk J Orthod 2021;34:202-6.
- 28. Rota E, Parrini S, Malekian K, Cugliari G, Mampieri G, Deregibus A, *et al.* Lower molar distalization using clear aligners: Bodily movement or uprighting? A preliminary study. Appl Sci 2022;12:7123.
- 29. Schupp W, Haubrich J, Ojima K, Dan C, Kumagai Y, Otsuka S. Accelerated Invisalign treatment of patients with a skeletal Class III. J Aligner Orthod 2017;1:37-57.

How to cite this article: Sabouni W, Al-Ibrahim HM. Roll, pitch, and yaw control using targeted mechanics in clear aligner therapy – A case report. APOS Trends Orthod. doi: 10.25259/APOS_256_2024