Diagnosis simplified-the angular cephalometric analyzing protractor

Abhay Kumar Jain, Sushma Shenoy, Raj Kumar Jaiswal

Department of Orthodontics and Dentofacial Orthopedics, Sardar Patel Post Graduate Institute of Dental and Medical Science, Lucknow, Uttar Pradesh, India

Abstract

The process of cephalometric analysis requires the use of either digital software or manual tracing techniques. Although many clinicians today utilize this software, a large number of orthodontists continue to use manual tracing techniques due to the increased cost and the lack of understanding in using digital software efficiently. Manual cephalometric tracing can be discouraging as it is time-consuming, cumbersome and in certain instances may require additional personnel. The angular cephalometric analyzing protractor is a device that can be used chairside on a digital cephalogram without having to trace outlines or draw cephalometric planes and angles and also does not require an acetate tracing sheet.

Key words: Angular cephalometric analyzing protractor, cephalometrics, orthodontic diagnosis

INTRODUCTION

The use of cephalometric radiographs makes it possible to study and predict growth, assess orthodontic treatment progress and surgical outcomes of dentofacial deformity treatment. [1-3] The process of cephalometric analysis requires the use of either digital software or manual tracing techniques. Although many clinicians today utilize this software, a large number of orthodontists continue to use manual tracing techniques due to the increased cost and the lack of understanding in using this software efficiently. However, in many instances, this process of manual cephalometric tracing can be discouraging as it is time-consuming and cumbersome and in certain instances may require additional personnel. [4] This generally delays orthodontic diagnosis.

A simplified diagnostic tool — the angular cephalometric analyzing protractor (ACAP) is a device that can be easily

Access this article online	
Quick Response Code:	
ESTATION OF THE PROPERTY OF TH	Website: www.apospublications.com
	DOI: 10.4103/2321-1407.139508

designed and used chairside on a digital cephalogram without having to trace outlines or draw cephalometric planes and angles and also does not require an acetate tracing sheet. This can be a quick and effective method for those clinicians who do not choose to use software, but strive to come to a correct diagnosis by means of manual tracings.

STEPS FOR FABRICATION OF ANGULAR CEPHALOMETRIC ANALYZING PROTRACTOR

- 1. Armamentarium required: Two 12 to 15 cm long round stainless steel wires of 0.016/0.018 inch dimensions, a simple geometric protractor and a small pin [Figure 1].
- The pin is attached to the center of the protractor after punching a hole through it. This can be simply done by heating the pin and passing it through and through at this point.
- 3. Two tiny helices of diameter slightly larger than that of the pin is formed at one end of both the round wires.
- 4. The two wires are then secured to the protractor by means of the pin by passing the helices over the pin.
- 5. The part of the pin that jets out through the other side is cut flush to the flat surface of the protractor. If the hole punched through the protractor using the

Address for Correspondence:

Dr. Abhay Kumar Jain, Department of Orthodontics and Dentofacial Orthopedics, Sardar Patel Post Graduate Institute of Dental and Medical Science, Lucknow, Uttar Pradesh, India. E-mail: docabhayjain@gmail.com

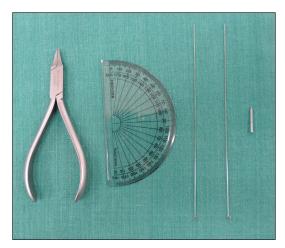

Figure 1: Armamentarium used

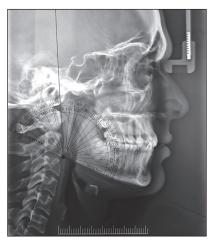

Figure 3: Gonial angle

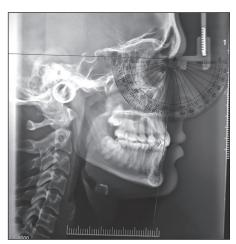

Figure 5: SNA angle

pin is not larger than the diameter of the pin itself, then it would fit snugly and will not be displaced. However, in the case of a loose fit or if displacement of the pin is anticipated, then a small amount of selfcure acrylic can be added on the other side to secure it firmly. However, it is important to ensure that the



Figure 2: Angular cephalometric analysing protractor

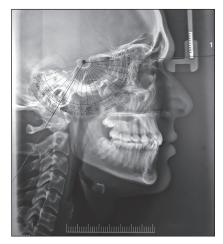

Figure 4: Saddle angle

- acrylic does not come in contact with the wire helices as it will prevent free movement.
- 6. The ACAP is now ready to use and can be used repeatedly for any number of cephalometric analyses [Figure 2].
- 7. The device can be placed directly on the radiograph at suitable points for deriving the necessary angular measurements that are most commonly required by a clinician for diagnosis and treatment planning.

Illustrations of a few angles routinely used are presented to give a clear picture of how the ACAP can be used. For example: Gonial angle [Figure 3], saddle angle [Figure 4], SNA angle [Figure 5], SNB angle [Figure 6], upper incisor to SN angle [Figure 7], lower incisor to mandibular plane angle [Figure 8] and nasolabial angle [Figure 9]. Although the measurements may not be as precise as manual tracing, it certainly helps in quicker diagnosis and also due to its simplicity, should motivate more clinicians to derive cephalometric data before initiating treatment.

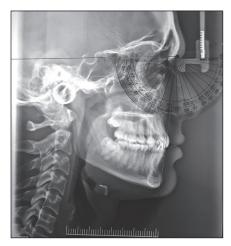

Figure 6: SNB angle

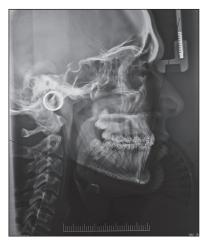

Figure 8: Lower incisor to mandibular plane

REFERENCES

- Baumrind S, Frantz RC. The reliability of head film measurements
 Conventional angular and linear measures. Am J Orthod 1971;60:505-17.
- 2. Ricketts RM. Perspectives in the clinical application of cephalometrics. The first fifty years. Angle Orthod 1981;51:115-50.
- Vig KD, Ellis E 3rd. Diagnosis and treatment planning for the surgical-orthodontic patient. Dent Clin North Am 1990;34:361-84.

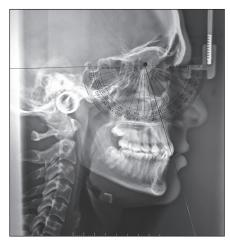

Figure 7: Upper incisor to SN and SNB angle

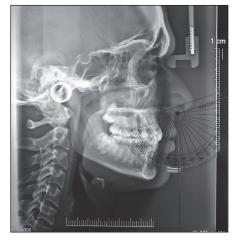

Figure 9: Nasolabial angle

 Albarakati SF, Kula KS, Ghoneima AA. The reliability and reproducibility of cephalometric measurements: A comparison of conventional and digital methods. Dentomaxillofac Radiol 2012;41:11-7.

How to cite this article: Jain AK, Shenoy S, Jaiswal RK. Diagnosis simplified-the angular cephalometric analyzing protractor. APOS Trends Orthod 2014;4:141-3.

Source of Support: Nil. Conflict of Interest: None declared.