

Clinical Pearl

APOS Trends in Orthodontics



Clinical guidelines to integrate temporary anchorage devices for bone-borne orthodontic appliances in the digital workflow

Simon Graf¹, Ismaeel Hansa²

¹Private Orthodontic Practice, Smile AG, Belp, Bern, Switzerland, ²Department of Orthodontics, European University College, Dubai, UAE.



First Author: Dr. Simon Graf.

***Corresponding author:** Ismaeel Hansa, Department of Orthodontics,

European University College, Building 27, 3rd Floor, DHCC, Dubai, UAE.

drismaeelhansa@gmail.com

Received : 16 June 19 Accepted : 26 August 19 Published : 28 September 19

DOI 10.25259/APOS_78_2019

Quick Response Code:





ABSTRACT

In this article, we demonstrate different approaches to enhance the integration of temporary anchorage devices in the digital workflow of the daily orthodontic practice. We describe methods of varying complexity which could be used depending on the equipment available in the orthodontic clinic.

Keywords: Digital workflow, Technology, Temporary anchorage devices, Three-dimensional orthodontics

INTRODUCTION

Over the past two decades, temporary anchorage devices (TADs) have become a vital part of orthodontic treatment, revolutionizing treatment possibilities in adults^[1,2] and adolescents,^[3,4] as well as in non-compliant patients.^[5,6] During the same period, the exponential development of digital technology has also drastically influenced the practice of orthodontics.^[7-10] However, the integration of TADs into the digital workflow has yet been rudimentary. Thus, guidelines are needed to help orthodontists integrate TADs in the modern orthodontic clinic.

Although few orthodontists have fully embraced a digital workflow and many do not have the latest equipment, clinicians may opt to integrate bone-borne appliances into their clinical repertoire. Some clinicians may possess cone-beam computed tomography (CBCT) machines and/or intraoral scanners, while others may utilize only conventional radiography and impressions. Hence, we aim to describe different ways to integrate TADs and bone-borne appliances in the digital workflow, depending on the available equipment.

CONVENTIONAL APPROACH

If only conventional radiographs and impressions (alginate or silicone) are available, the TADs are first placed in the ideal location within the T-Zone described by Ludwig *et al.*^[11] and an impression is made with (or without) impression caps. Thereafter, the impression is either scanned directly or the cast is poured and scanned indirectly, using a desktop scanner or a CBCT machine at an orthodontic laboratory. The resulting three-dimensional (3D) file (e.g. STL file) then needs to be inspected to determine if the TAD head is clearly

This is an open-access article distributed under the terms of the Creative Commons Attribution-Non Commercial-Share Alike 4.0 License, which allows others to remix, tweak, and build upon the work non-commercially, as long as the author is credited and the new creations are licensed under the identical terms. ©2019 Published by Scientific Scholar on behalf of APOS Trends in Orthodontics

distinguishable. If not completely distinguishable, the TAD head on the 3D image needs to be replaced using a digital implant analog to provide clear borders of the implant head [Figures 1-4]. A superimposition in the 3D space requires three clearly defined spots to overlay an object. If an impression cap was used, the cap first needs to be removed digitally. The easiest way to perform the superimposition is with a two-piece, or two-step, digital implant analog, provided by the implant company. The first step is to place and superimpose the digital implant analog with the cap over the scanned implant head, then with a single click, the impression cap is removed or replaced with the implant analog without the cap. Subsequently, the STL file with the clearly defined TAD head can be printed and used to fabricate a TAD-supported device using the conventional device or can be used for a virtual design and print of the appliance.^[12,13]



Figure 1: Digital temporary anchorage devices superimposition. Adding the digital analog (with an expansion screw inserted for virtual appliance design).

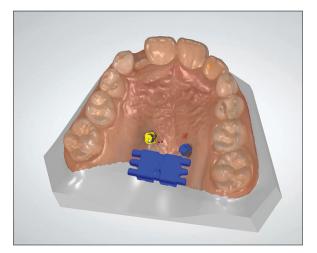

Figure 2: Digital temporary anchorage devices superimposition final position reached (with an expansion screw inserted for virtual appliance design).

INTRAORAL SCAN

If an intraoral scanner is available, the TAD head can be readily scanned. Some scanners are incapable of capturing metal structures, therefore, for these scanners, powder



Figure 3: Digital temporary anchorage devices superimposition final position (with an expansion screw inserted for virtual appliance design).

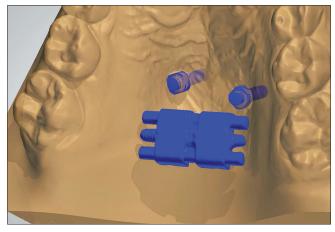

Figure 4: Digital temporary anchorage devices superimposition final position three-dimensional check with different transparencies (with an expansion screw).

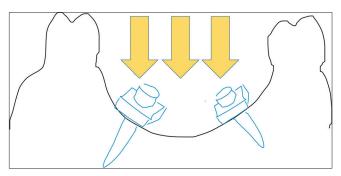

Figure 5: Scan beam during temporary anchorage devices scan.

(according to the scanner instructions) or occlusion spray (3M, used for prosthodontic occlusion check) is required.^[13]

There are some fundamental concepts to consider when scanning the implant head. An intraoral scanner (specifically

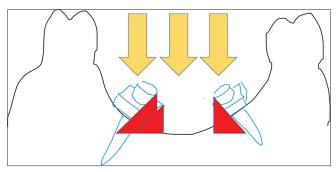

Figure 6: Scan beam during temporary anchorage devices (TADs) scan demonstrating undercuts and shadow of the TAD shoulder.

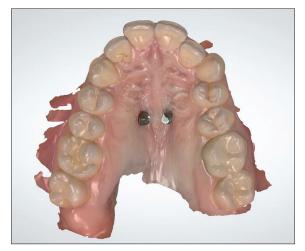

Figure 7: Incomplete intraoral scan of the temporary anchorage devices.

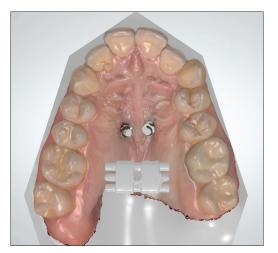

Figure 8: Temporary anchorage devices scan intraoral with digital analog superimposition.

the software) relies on a continuous surface. Consequently, if the implant shoulder is too wide and the light beam of the

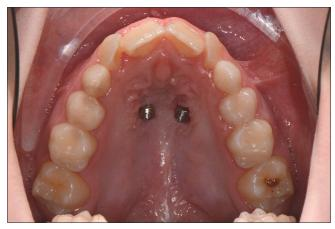

Figure 9: Occlusion with temporary anchorage devices *in situ* without scan bodies.

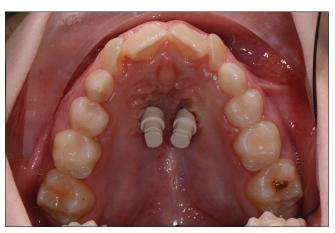

Figure 10: Occlusion with temporary anchorage devices *in situ* with scan bodies.

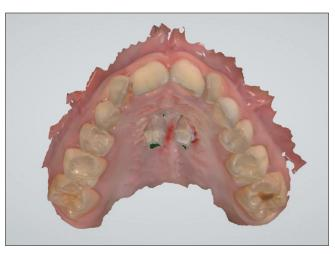

Figure 11: Occlusion scan with temporary anchorage devices *in situ* with scan bodies.

scanner cannot pass beneath it [Figures 5 and 6], the software will delete the implant head as it is identified as an artifact. There must be a connection from the palatal surface to the implant head for the head to be recognized as "real" by the software and not be deleted. To reduce this risk, it is the best to insert the TAD until the shoulder has a solid contact with the palatal mucosa. If this is not possible, orthodontic wax can be gently adapted around the implant neck (being careful not to cover the coupling part of the TAD) to provide a good continuous surface for the scanner to capture accurately. Depending on the shape and contour of the palate, it is not always possible to scan the entire implant head [Figure 7] as the light beam cannot pass beneath the implant head. In these cases, a digital implant analog (described as before) [Figure 8] is mandatory to provide a distinct TAD head for the production of an appliance. If the position of the TAD

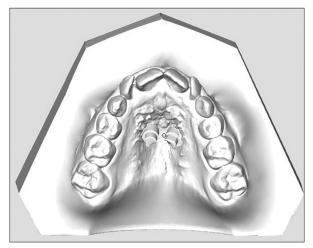

Figure 12: Digital cast with PSM scan body maxi.

does not allow a proper scan, a scan body may help. A scan body is similar to an impression cap and is produced from a material that is easily captured by the scanner. Different TAD companies provide different designs for scan bodies (e.g., PSM Medical Solutions, Tuttlingen, Germany) [Figures 9-12]. The STL files then need to be processed with the digital implant analog as described previously in the classical approach.

CEPHALOMETRIC RADIOGRAPHY AND INTRAORAL SCAN

If an intraoral scan and cephalometric radiograph are available, these can be used for a virtual setup with palatal TADs. A digital cast generated from a conventional alginate impression could be used as well.

Onyxceph software (Image instruments, Chemnitz, Germany) allows for merging of the 3D cast with a cephalometric radiograph by superimposition over the incisors. This allows for planning of the position of the TADs in the palate based on the bone thickness seen on the cephalometric radiograph [Figures 13-16]. The TADs, available in a library, are positioned using the software at the appropriate location for the appliance. It is then possible to print the cast and produce the appliance with a surgical splint to guide the TAD placement. The appliance can be fabricated conventionally on the printed cast or can be designed digitally and printed directly. The same protocol can be used for fabricating the surgical splint with the appropriate drill guide. With this protocol, it is possible to insert the TADs and fit the orthodontic appliance in one session, thus reducing chair time and number of appointments for the patient and orthodontist.

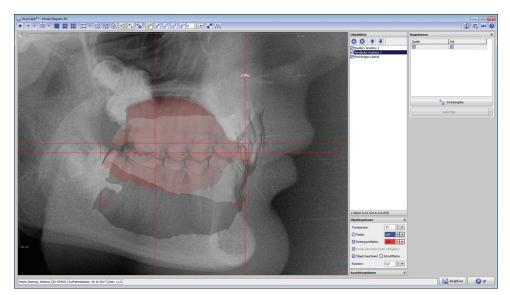

Figure 13: Temporary anchorage devices match by Onyxceph.

CBCT AND INTRAORAL SCAN

The ideal clinical setup for a digital workflow is with a CBCT machine and an intraoral scanner. With this setup, it is possible to plan the position of the TADs entirely in 3D. The intraoral scan is superimposed on the CBCT and the ideal TAD and appliance location are planned. If the appliance is fitted to the implant head and tooth surface only (and not the mucosa), it is possible to skip the intraoral scan completely, as the surface of the tooth can be clearly discerned by the CBCT. The appliance can then be designed digitally and a tooth-supported surgical splint can be printed. If there

is any contact of the appliance on the palatal mucosa, it is vital to utilize and superimpose the intraoral scan over the CBCT to avoid fitting problems during insertion in the mouth. Another method of fabrication of the appliance and surgical splint is on the 3D-printed cast with the planned TADs inserted. If the orthodontic clinic is not equipped with a laboratory, it is possible to outsource that step (e.g., Easy Driver system, Union Tech Lab, Italy) [Figures 17-21]. The Onyxceph software (Image instruments, Chemnitz, Germany) also offers the processing and merging of the CBCT and the intraoral scan [Figures 22 and 23].

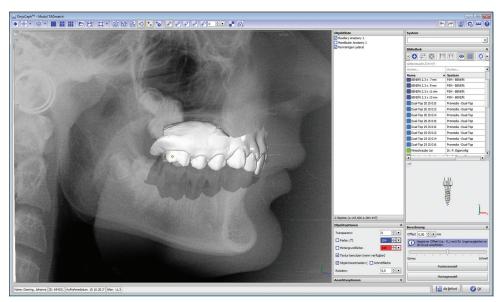

Figure 14: Matching the intraoral scan with the Ceph.

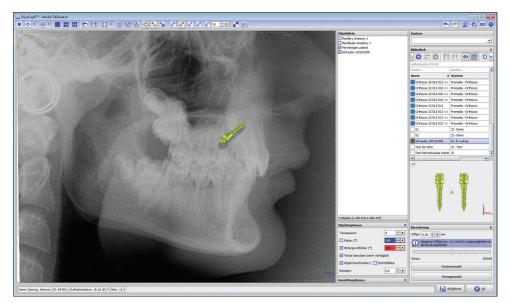

Figure 15: Check of the temporary anchorage devices position in relation to bone availability.

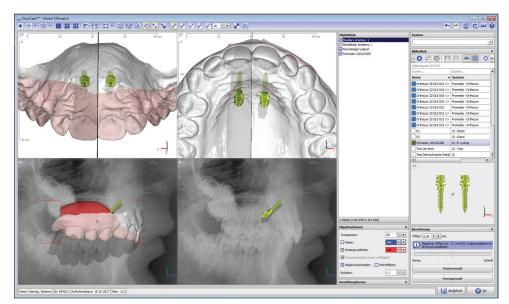

Figure 16: Matching the temporary anchorage devices with the combined scan and Ceph.

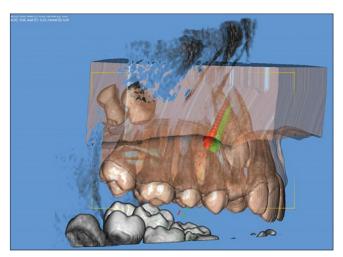

Figure 17: Easydriver match of the scan and cone-beam computed tomography (Homepage Uniontech).

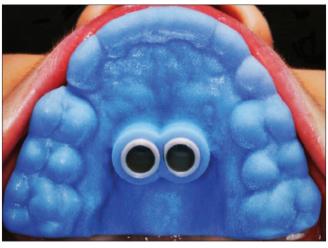

Figure 19: Temporary anchorage devices positioning splint offered by Easydriver, Uniontech (Homepage Uniontech).

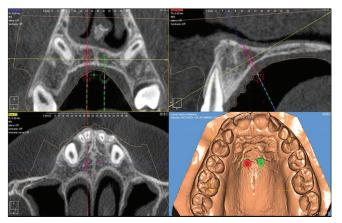

Figure 18: Check of the temporary anchorage devices position with the Easydriver system (Homepage Uniontech).

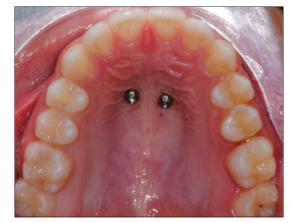

Figure 20: Temporary anchorage devices *in situ* with the Easydriver splint (Homepage Uniontech).

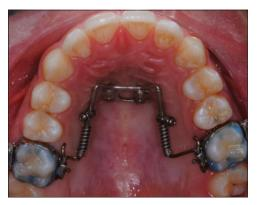

Figure 21: Benefit system inserted in the same appointment with the temporary anchorage devices, due to the Easydriver system (Homepage Uniontech).

DISCUSSION

The more technology advances for intraoral scanning and virtual planning software, the easier the combination of TADs and other preformed parts will become for our orthodontic treatment. We are standing on the edge of a paradigm shift in orthodontics, transitioning from analog orthodontics to digital orthodontics, and every clinician has to ask themselves if and when they will be ready to make the jump.^[10,14,15] However, in the private clinical setting, this decision must also be financially viable. Based on this, it may be easier to adapt slowly by initially outsourcing certain steps, until cost and efficiency allow for complete inhouse fabrication. The scope of 3D and digital technologies is not only limited to TADs or bone-borne appliances but

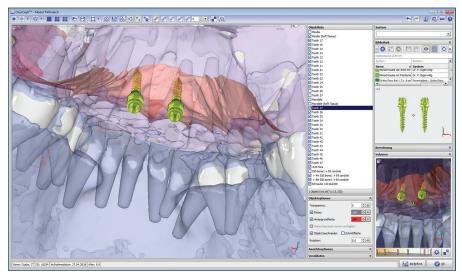

Figure 22: Planning of the temporary anchorage devices with Onyxceph on an intraoral scan (with hypothetic roots) and cone-beam computed tomography.

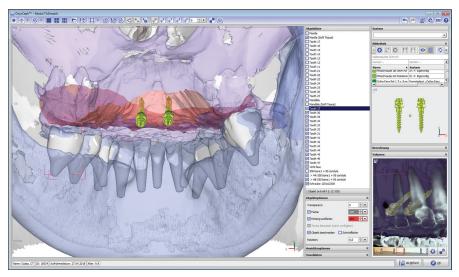

Figure 23: Position check of the temporary anchorage devices with Onyxceph on an intraoral scan (with hypothetic roots) and cone-beam computed tomography.

also includes 3D-printed removable appliances, $^{[16]}$ indirect bonding, $^{[8]}$ clear aligners, $^{[16-18]}$ customized appliances, $^{[19-23]}$ and for retention. $^{[16,24]}$

CONCLUSION

To remain at the forefront of advancement in the field of orthodontics, every clinician should consider when is the right time to fully commit to the digital era. Embracing new technology, sooner rather than later, will hopefully push the orthodontic specialty to new heights by allowing us to expand our boundaries in efficiency and effectiveness and improve orthodontic care.

Declaration of patient consent

Patient's consent not required as patients identity is not disclosed or compromised.

Financial support and sponsorship

Nil.

Conflicts of interest

There are no conflicts of interest.

REFERENCES

- Costa A, Raffainl M, Melsen B. Miniscrews as orthodontic anchorage: A preliminary report. Int J Adult Orthodon Orthognath Surg 1998;13:201-9.
- 2. Luzi C, Verna C, Melsen B. Guidelines for success in placement of orthodontic mini-implants. J Clin Orthod 2009;43:39-44.
- Ngan P, Moon W. Evolution of class III treatment in orthodontics. Am J Orthod Dentofacial Orthop 2015;148:22-36.
- Wilmes B, Vasudavan S, Drescher D. Maxillary molar mesialization with the use of palatal mini-implants for direct anchorage in an adolescent patient. Am J Orthod Dentofacial Orthop 2019;155:725-32.
- 5. Wilmes B, Nienkemper M, Ludwig B, Kau CH, Pauls A, Drescher D, *et al.* Esthetic class II treatment with the beneslider and aligners. J Clin Orthod 2012;46:390-8.
- 6. Ravera S, Castroflorio T, Garino F, Daher S, Cugliari G, Deregibus A, *et al.* Maxillary molar distalization with aligners in adult patients: A multicenter retrospective study. Prog Orthod 2016;17:12.
- 7. Mah JK, Yi L, Huang RC, Choo H. Advanced applications of cone beam computed tomography in orthodontics. Semin

Orthod 2011;17:57-71.

- 8. Christensen LR, Cope JB. Digital technology for indirect bonding. Semin Orthod 2018;24:451-60.
- 9. Vaid NR. Digital technologies in orthodontics an update. Semin Orthod 2018;24:373-5.
- Hansa I, Semaan SJ, Vaid NR, Ferguson DJ. Remote monitoring and "Tele-orthodontics": Concept, scope and applications. Semin Orthod 2018;24:470-81.
- Ludwig B, Glasl B, Bowman JS, Wilmes B, Kinzinger GS, Lisson JA. Palatal guidelines miniscrew. J Clin Orthod 2011;45:433-41.
- 12. Clausa D, Radekeb J, Zinta M, Vogelb AB, Satravahab Y, Kilic F. Generation of 3D digital models of the dental arches using optical scanning techniques. Semin Orthod 2018;24:416-29.
- Graf S, Vasudavan S, Wilmes B. CAD-CAM design and 3-dimensional printing of mini-implant retained orthodontic appliances. Am J Orthod Dentofacial Orthop 2018;154:877-82.
- Tarraf NE, Ali DM. Present and the future of digital orthodontics[☆]. Semin Orthod 2018;24:376-85.
- 15. Vaid N. Up in the air : Orthodontic technology unplugged! APOS Trends Orthod 2017;7:1.
- 16. Christensen LR. Digital workflows in orthodontics. J Clin Orthod 2018;52:34-44.
- 17. Wheeler TT. Orthodontic clear aligner treatment. Semin Orthod 2017;23:83-9.
- Gierie WV. Clear aligner therapy: An overview. J Clin Orthod 2018;52:665-74.
- 19. Brown MW, Koroluk L, Ko CC, Zhang K, Chen M, Nguyen T, *et al.* Effectiveness and efficiency of a CAD/CAM orthodontic bracket system. Am J Orthod Dentofacial Orthop 2015;148:1067-74.
- Awad MG, Ellouze S, Ashley S, Vaid N, Makki L, Ferguson DJ. Accuracy of digital predictions with CAD/CAM labial and lingual appliances: A retrospective cohort study. Semin Orthod 2018;24:393-406.
- 21. Nguyen T, Jackson T. 3D technologies for precision in orthodontics. Semin Orthod 2018;24:386-92.
- 22. Graf S, Cornelis MA, Hauber Gameiro G, Cattaneo PM. Computer-aided design and manufacture of hyrax devices: Can we really go digital? Am J Orthod Dentofacial Orthop 2017;152:870-4.
- 23. Graf S. Clinical guidelines for direct printed metal orthodontic appliances. Semin Orthod 2018;24:461-9.
- 24. Kravitz ND, Grauer D, Schumacher P, Jo YM. Memotain: A CAD/CAM nickel-titanium lingual retainer. Am J Orthod Dentofacial Orthop 2017;151:812-5.

How to cite this article: Graf S, Hansa I. Clinical guidelines to integrate temporary anchorage devices for bone-borne orthodontic appliances in the digital workflow. APOS Trends Orthod 2019;9(3):182-9.